中文題目:腦神經術後的混合性念珠菌腦膜炎

英文題目: A case of mixed Candida infection of CNS following neurosurgery

作 者:陳冠亘¹ 黄崇豪^{1.2}

服務單位:高雄醫學大學附設醫院 1內科部 2感染內科

Introduction: Candida infection of the central nervous system(CNS) mostly presents as meningitis.

The risk includes premature neonate, immunocompromised patient and neurosurgery¹. Among the CNS infection following neurosurgery, the incidence of *Candida* infection was relatively rare but can be life-threatening.² We present a case of mixed *Candida* species infection of CNS after craniectomy.

Case Presentation: A 58 year-old female with communicating hydrocephalus due to

subarachnoid hemorrhage s/p left parietal V-P shunt insertion six years ago presented a 6-month history of unsteady gait and frequent falling down. The brain CT revealed left cerebellopontine angle tumor. The suboccipital craniectomy was performed three day later. The pathology showed schwannoma. However, fever and consciousness disturbance were noted on post-operation day(POD) 10. Giemsa stain found yeast with pseudohyphae. Micafugin (100 mg QD IVD) was added initially. Ventriculo-peritoneal(VP) shunt was revised on POD 14. Micafugin was changed to fluconazole(500 mg QD IVD) on POD 15 because CSF culture showed *Candida albican*. Owing to high fever and abdominal pain on POD 27, abdomen CT showed thickening of the peritoneum along the tract of the VP catheter with adjacent fat plane infiltrations. Under the impression of peritonitis and VP shunt related meningitis, Vancomycin(1g Q6H) and ceftazidime(2g Q8H) were given during POD27-41. The VP shunt was revised again on POD 28. CSF Gram stain showed bulging yeast and culture revealed C. glabrata on POD30. The VP shunt was removed and extraventricular drainage(EVD) was established on POD 37. VP shunt re-implanted on POD 56. Fluconazole was discontinued on POD 61(total course: 47 days) because of clinical improvement, resolution in CSF data without pathogen growth. Then, she was discharged on POD 78.

<u>Discussion</u>: The classic symptoms of *Candida* meningitis were headache, consciousness change, neck stiffness and fever as bacterial meningitis. The major predisposing factors of VP shunt-related *Candida* meningitis were recent bacterial meningitis, neurosurgery, and abdominal complications.

Among neurosurgery-related *Candida* meningitis, there have been reports of neutrophilic pleocytosis in 62% of cases. This means a more difficult to distinguish from bacterial meningitis. In our case, the serial CSF analysis showed neutrophilic pleocytosis.

The positive rate of CSF Gram stain is 40% and the positive rate of CSF cultures is about 80%. C. albican is the most common pathogen and C. glabrata is rare. We presented a extremely rare case of C. albican and C.glabrata mixed infection of CNS following neurosurgery. There have no such case report so far.

The choice of induction therapy is liposomal amphotericin B (3-5 mg/kg/day IVD) with/without flucytosine (25 mg/kg PO QID). Fluconazole has good CNS penetration and can be used as step-down therapy (6 to 12 mg/kg PO/IV QD) if the *Candida* are susceptible species.

Echinocandins should not be use due to poor CSF penetration.³ The antifungal therapy should be continued until resolution of CSF data, radiographic and clinical abnormality.⁷ It may take weeks to months. Removal of infected ventricular devices is also recommended. In our case, the patient initially received micafungin which was shifted to fluconazole latter. The VP shunt was revised and removed several times for infection control. The total fluconazole course was 47 days. Finally, the *Candida* infection of CNS was successfully resolved.

The mortality rate of neurosurgery related Candida meningitis was 10-27%. 2.6

Reference

- 1. Jorge Sánchez—Portocarreroa . The central nervous system and infection by Candida species. Diagn Microbiol Infect Dis. 2000 Jul;37(3):169-79. Review.
- 2. O'Brien D. Candida infection of the central nervous system following neurosurgery: a 12-year review. Acta Neurochir (Wien). 2011 Jun;153(6):1347-50.
- 3. Panackal, Anil A. Fungal Infections of the Central Nervous System. Continuum (Minneap Minn) 2015;21(6):1662–1678
- 4. Sánchez-Portocarrero J, Martín-Rabadán P, Saldaña CJ, Pérez-Cecilia E. Candida cerebrospinal fluid shunt infection. Report of two new cases and review of the literature. Diagn Microbiol Infect Dis. 1994;20(1):33.
- 5. Fernandez M, Moylett EH, Noyola DE, Baker CJ. Candidal meningitis in neonates: a 10-year review. Clin Infect Dis. 2000;31(2):458.

- 6. M.H. Nguyen, V.L. Yu. Meningitis caused by *Candida* species: an emerging problem in neurosurgical patients. Clin Infect Dis, 21 (1995), pp. 323–327.
- 7. Pappas PG. Clinical practice guidelines for the management of candidiasis: 2009 update by the Infectious Diseases Society of America. Clin Infect Dis. 2009 Mar 1;48(5):503-35. doi: 10.1086/596757

Giemsa stain(10/22)

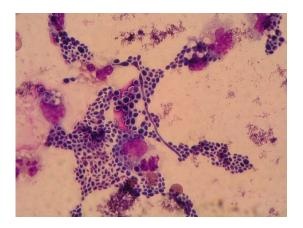

Gram stain(11/10)

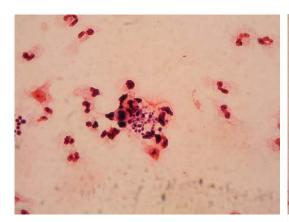

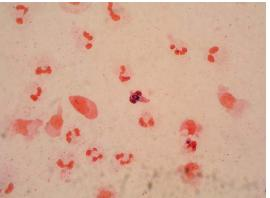

| 內科醫學會 105 年年會「海報展示」 報名表 |
|---|
| 姓 名: 陳冠亘 單位科別: 高醫內科部 |
| 聯絡電話:(07)3121101 轉 5107 傳真: |
| 聯絡地址: 高雄市 807 自由一路 100 號 啟川大樓 12 樓 內科醫局 |
| 海報題目: |
| 中文題目:腦神經術後的混合性念珠菌腦膜炎 |
| 英文題目:A case of mixed Candida infection of CNS following neurosurgery. |
| |
| 海報頪別:1. □「原著論文」(請續填 <i>第一作者身分</i>) 2. ■「病例報告」 |
| 第一作者身分:□:非「住院醫師或 Fellow」 |
| ■:「內科住院醫師或 Fellow」,選擇參賽項目(二擇一):□「Oral presentation」 |
| ■「海報展示」 |
| |