中文題目:以外科減壓合併導管介入手術成功治療嚴重下肢深層靜脈栓塞併發急性腔室症候群

英文題目: A case of severe deep venous thrombosis complicated with acute compartment syndrome treated by surgical decompression and endovascular intervention

作 者:劉宜學<sup>1</sup>, 紀乃宇<sup>1,2</sup>,張景棠<sup>1,2</sup>, 李文賢<sup>1,2,3</sup>, 蘇河名<sup>1,2,3</sup>, 林宗憲<sup>1,2,3</sup>, 許栢超<sup>1,2,3</sup>

服務單位:高雄醫學大學附設中和紀念醫院 1內科部 2心臟血管內科 3高雄醫學大學醫學院醫學系內科

#### Introduction

Venous thromboembolism (VTE) is estimated to cause at least 3 million deaths a year worldwide and also cause lots of morbidities such as post-thrombotic syndrome (PTS), venous ulcer, and chronic thromboembolic pulmonary hypertension. Most deep vein thrombosis (DVTs) are confined to the thigh or the lower leg and are not the candidates for endovascular therapy (EVT). However, acute iliofemoral DVTs have a more severe spectrum of presentations and PTS is more common in this population. Phlegmasia Cerulea Dolens (PCD) is an uncommon severe form of DVT which results from extensive thrombotic occlusion of the major and the collateral veins of an extremity. It is characterized by sudden severe pain, swelling, cyanosis and edema of the affected limb. Early EVT to remove iliofemoral thrombus and correct underlying anatomical abnormalities with stent implantation may help improve long-term outcomes. Although EVT for acute iliofemoral DVT was reported in the literature<sup>1-4</sup>, however, there was rare case reporting about PCD complicated with acute compartment syndrome treated by surgical decompression and EVT.

## **Case Presentation**

Herein we reported an elderly man suffering from left leg swelling and was brought to emergency department for first aid. Initially acute peripheral artery occlusive disease was suspected due to left extremity with coldness and cyanotic change (Figure 1). However, computed tomography showed severe DVT involving inferior vena cava, left common iliac vein, common femoral vein, superficial and deep femoral veins. Emergent fasciotomy was performed for acute compartment syndrome by surgeons (Figure 2A). Later cardiovascular division was consulted for further EVT for left leg DVT. We performed catheter-directed thrombolysis with urokinase for several days and further percutaneous transluminal angioplasty in combination with left common iliac vein stenting was done to regain adequate venous blood flow to inferior vena cava (Figure 2C and 2D). After the cooperation of surgical decompression and EVT, the patient's left leg became warm and gradually relief of

## swelling (Figure 2B).

# **Conclusion**

In conclusion, there is high risk of amputation and even mortality for severe DVT complicated with acute compartment syndrome. Our case reminds physicians that combination of surgical decompression and EVT might be a good treatment strategy for these high risk patients.

Figure 1: Left leg severe DVT complicated with acute compartment syndrome

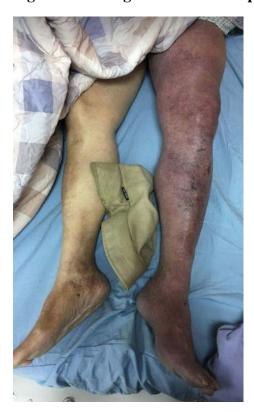

Figure 2A, 2B, 2C, 2D

**Figure 2A:** Emergent fasciotomy was performed for acute compartment syndrome by surgeons

Figure 2B: After the cooperation of surgical decompression and EVT, the patient's

left leg became warm and gradually relief of swelling

**Figure 2C:** Left leg venography before EVT

Figure 2D: Left leg venography post EVT

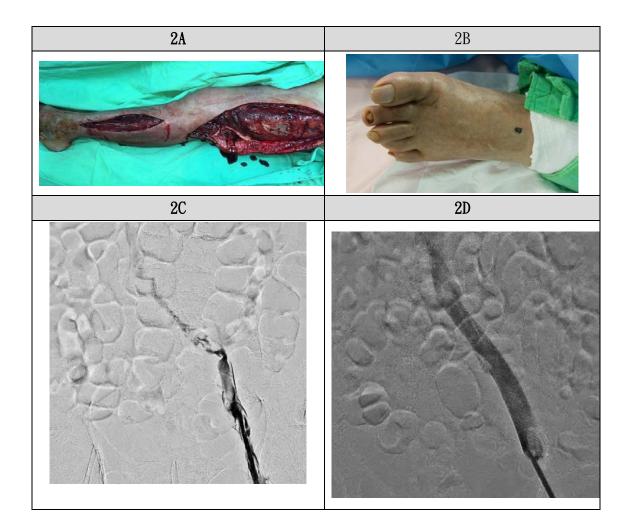

# **Reference:**

- 1. Pernès JM, Auguste M, Kovarski S, Borie H, Renaudin JM, Coppe G. Acute deep vein thrombosis and endovascular techniques: It is time for a new aggiornamento! Diagn Interv Imaging. 2012 Oct; 93(10):725-33.
- 2. Sista AK, Vedantham S, Kaufman JA, Madoff DC. Endovascular Interventions for Acute and Chronic Lower Extremity Deep Venous Disease: State of the Art. Radiology. 2015 Jul; 276(1):31-53.
- 3. Rich K. Iliofemoral deep vein thrombosis: Percutaneous endovascular treatment options. J Vasc Nurs. 2015 Jun; 33(2):47-53.
- 4. Robertson L, McBride O, Burdess A. Pharmacomechanical thrombectomy for iliofemoral deep vein thrombosis. Cochrane Database Syst Rev. 2016 Nov 4; 11:CD011536.